Muir-Torre Tumor (Cystic Sebaceous Neoplasm with Adenomatous and Sebaceoma Features)

Pearls



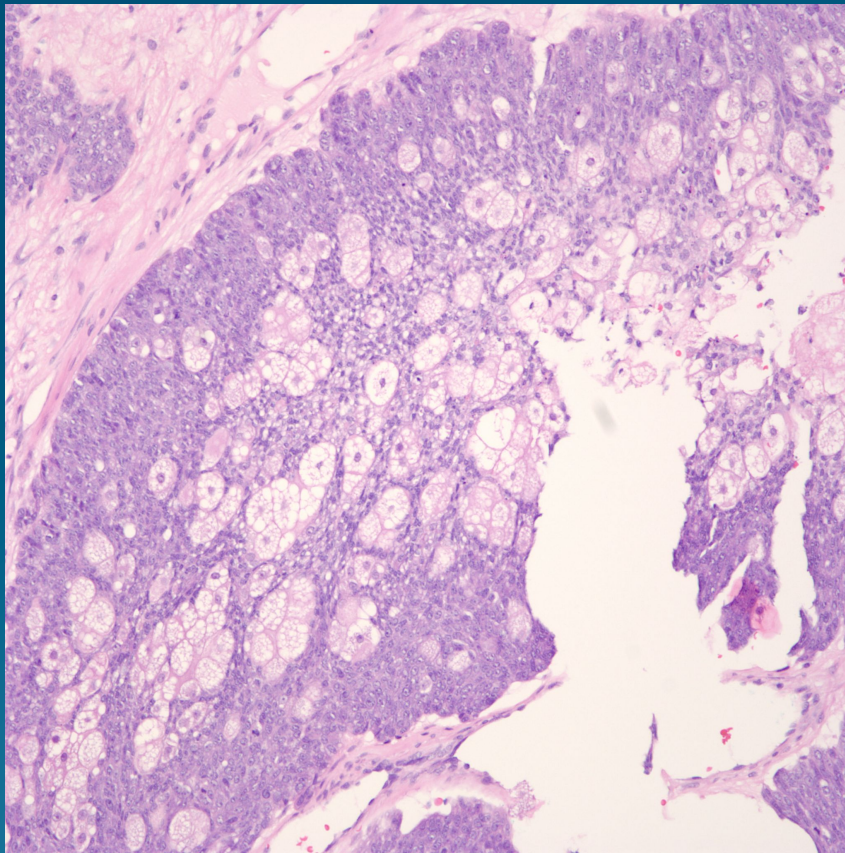

- Any atypical sebaceous neoplasm especially with verruciform epidermal hyperplasia or cystic change should raise the clinical possibility of Muir-Torre Syndrome
- May do further tissue analysis examining for loss of DNA mismatch repair genes